

LITERATÚRA

1. Glik LR, Gogel IA, Ramachandran S, et al. Unilateral latero-thoracic exanthema in association with coronavirus disease 2019. *JAAD Case Reports* 2020;6:900-901.
2. Cohen-Sors R, Dadbn A, Pezron J, et al. Assymetric perifle-xular exanthema of childhood and influenza virus infection. *Dermatol Online J* 2020;26:13030/qt0qw93417.
3. Kharayat V, Sinha P, Krishnan L, et al. Unilateral latero-tho-racic exanthema (ULTE) as a possible adverse effect of Co-vid-19 vaccine. *Indian Dermatol Online J* 2022;13:420-422.
4. Valencia-Herrera A, Ganoza-Grandos L, Camargo-Sánchez K, et al. Asymmetrical Periflexular Exanthema Associated with SARS CoV-2 Infection in a Pediatric Patient. *Acta Derm Venerol* 2023; 103: adv00839. DOI:10.2340/actadvv102.3499.
5. Romero de Ávila Montoya JM, Huetto Najarro A, Barbera Perez PM, et al. Asymetric periflexular exanthema of child-hood: 2 case reports. *Arch Argent Pediatr* 2020;118:400-404.
6. Beak YS, Oh CH, Song HJ, Son SB. Assymmetrical periflexu-lar exanthema of childhood with concurrence of molluscum contagiosum infection. *Clin Exp Dermatol* 2011;36:676-677.
7. Dar NR, Raza N. Assymetrical periflexular exanthema exhib-iting pseudoisomorphic Köbner response in an adult. *Clin Exp Dermatol* 2009;34:808-810.
8. Ferrante S, Gragasin MD, Andrei I, Metelista MD. Unila-teral latero-thoracic exanthema. *CMAJ* 2012. DOI:10.1503/cmaj.110315.
9. Almatrafi SF, Aljabri MM. Unilateral latero-thoracic exanthe-ma: A case report. *Dermatol Case Rep* 2020;5:169.

**Pediatrie
pro praxi**
na rok 2024

**Už máte
předplaceno?**

 **SOLEN**
let s vámi



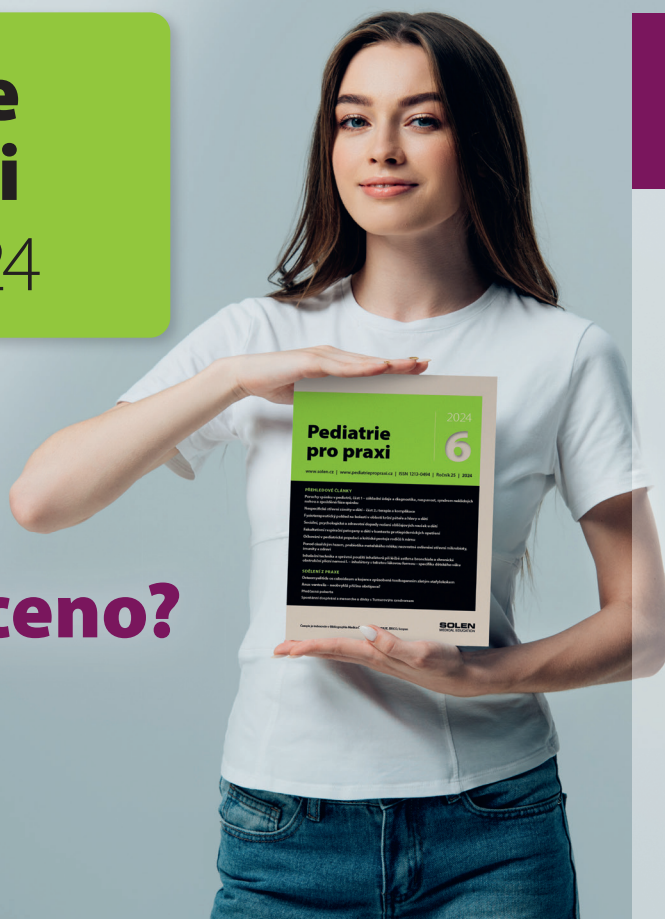

**PŘEDPLATNÝM
ČASOPISU
NA ROK 2024
ZÍSKÁTE**

6 čísel ve vaší schránce

Tematická suplementa

Čtení na tabletech,
PC a telefonech

Přístup do archivu
časopisu on-line

OBJEDNÁVEJTE

www.pediatriepropraxi.cz

předplatne@solen.cz

585 204 335

